COMPLETE ARTERIAL REVASCULARISATION IN ELDER PATIENTS

Aim: The aim of this study was to evaluate the early and mid-term results of total arterial myocardial revascularization in elderly patients.

Material and Method: 65 patients aged 60 years and older (mean 64.8+5.4, range 60-78 years) who underwent total arterial myocardial revascularization between January 2002 and June 2004 were evaluated prospectively. 41 patients (63.1%) had three-vessel coronary artery disease, 18(27.7%) had two-vessel disease and 6(9.2%) with left main lesion. 22 patients had an old myocardial infarction and 11 unstabile angina pectoris. Mean EF was 55%. All patients underwent TAMR. In total 167 distal anastomoses were constructed (2.6 per patient) Pedicled LITA and RITA, free RITA and Radial arter were used as single or composite T-or Y- graft.

Results: Patient were followed-up in a mean period of 17.6+7.3 months (range 1-28 month). There was no ocluded grafts in the early postoperative period (less than 90 days) patency 100%. Late(mean 16+2 month) LITA patency was 98.1% (one graft ocluded), RITA patency was 93.4% (one graft ocluded) and RA patency was 93.2% (three grafts ocluded).One patient died in this period (1.5%) one underwent PTCA (1.5%) two suffered angina pectoris (3.1%), there was no reoperation in this period.

Conclusion: This study showed that using only arterial conduits in coronary bypass surgery in elderly (patient aged over 60 years) were clearly evident with respect to higher patency rate, surgical reintervention and freedom from cardiac events.

The choice of graft in CABG has been searched many times. In recent years, due to coronary reoperations, use of arterial grafts and thought of complete arterial revascularisation became much more popular (1). Nowadays the researches focus on postoperative hemodynamic effects in early period and patency rate of the grafts in late period. The first usage of saphenous vein graft was for the revascularisation of RCA and this was performed in 1967(2). Later on, LITA was anotomosed to LAD and so it has been begun to use arterial grafts have in CABG widely (3). In early postoperative period, the patency has been associated with the preparation of the graft, the pathology of the coronary arteries and operative procedure while in late postoperative period (5 years

FARUK CINGÖZ, MD, CELALETTIN GÜNAY, MD, ALPER UCAK, MD,* M. ERIN TÜYSÜZ, MD, ERKAN KURALAY, MD, HARUN TATAR, MD

From:

Gulhane Military Medical Academy Department Of Cardiovascular Surgey, Ankara/ TURKEY *GATA Haydarpasa Training Hospital, Department Of Cardiovascular Surgey, Istanbul/ TURKEY

Address for

reprints: Dr. Faruk Cingöz GATA Subay Lojmanlari, Serter Apt. 2/9 06018 / ETLIK ANKARA / TURKEY Phone: +90 312 3046789 E-mail: fcingoz@yahoo.com

Complete Arterial Revascularisation in Elder Patients

Volume 9, Number 1, 2005

later) it has been associated with the nature of the graft (4-5).

The aim of this study is to report the importance of complete arterial revascularisation of patients over the age of 60, and to report the patency with angiographic images taken both in early and late postoperative period. okers.

MATERIALS AND METHODS

In Gülhane Military Medical Academy Department Of Cardiovascular Surgery, 904 patients was performed CABG between January 2002-June 2004. 406 of patients were over the age of 60. 65 patients, over the age of 60, who underwent a procedure of complete arterial revascularisation with the use of one or more LITA, RITA and RA grafts were included to the study. The distinguishing features of patients are seen in Table-1.

Table 1.Patient's features

Patients					
Male/F	emale	48/17			
		(%73.8/%26.2)			
Age		64.8±5.4			
Risc Factors					
	Diabetes mellitus	14 (%21.5)			
	Hypertension	38 (%58.5)			
	Family History	45 (%69.2)			
	Smoking	46 (%70.8)			
	Hiperkolesterolemia	41 (%63.1)			
	Obesity	12 (%18.4)			
MI		22 (%33.8)			
Unstabil angina pectoris		11(%16.9)			
Coronary angiography					
	LMCA	6 (%9.2)			
	3 vessels	41 (%63.1)			
	2 vessels	18 (%27.7)			
LVEDP (mmHg)		12±5			
LVEF(%)		55±9			
Functional capacity					
NYHA	Ι	4 (%6.2)			
	II	38 (%58.5)			
	III	17 (%26.2)			
	IV	6 (%9.3)			

48 (%73.8) of patients were male, while 17 (%26.2) of were female idi. The youngest

Koşuyolu Heart Journal

patient was 60 years old and the oldest one was 78 years old. The mean of age was 64.8 ± 5.4 . Age, both angiographically and anotomically larger calibrated target coronary arteries, no diffuse CAD in the target coronary artery, and >70% occlusion were significant for the choice of the patients.

Allen's test was performed for the patients for whom the use of RA was decided. In the peroperative period the arm that radial artery was harvested monitorised with pulse oximeter. Thorax was opened with median sternotomy for all patients. Untill the bifurcation on the xhiphoid, a pediculated LITA was harvested with the use of low current diatermia (20J) and hemoclips (atrauclip titanium, Pilling, Co. USA) then, papaverin (60 mg/ml) was injected over it and finally the graft was put on a sponge. During the harvesting of LITA, pericard was not opened. If RİTA was planned to harvest, it was performed before cutting the distal of LITA. After systemic heparinisation, firstly RITA's and then LITA's distal end was cut.

If it was decided to use the RA, non dominat arm radial artery, generally left RA was harvested in the same time with LITA. Before harvesting RA, its radius, quality and the presence of any calcification was evaluated by performing a small incision over the wrist. It is harvested as pediculated with accompanying veins. While perfoming it diatermia was not used but hemoclips were. Then 2.5 mg nitroglycerine, 5 mg verapamil, 0.2 mEq %8.4 sodium bicarbonate and 500 ünits heparin were added to 300 cc ringer lactat solution (Mong-Kong) and the harvested RA was put into it for 10 minutes. 10 cc patient blood was added to this solution. Before harvesting RA, the infusion of 0.1 mg/kg/min and 0.3-05 mg/kg/min nitroglycerin was started and it continued for 24 hours. Standart cannulation was performed in all patients. with membrane oxigenator (Dideco D 708 Simplex, 41037 Mirandola-İtaly), roller pomp (Cobe Cardiovascular INC, Arvada CO 80004-3599 USA) Operations were performed under CPB. After applying X-clamp, all of the patient were given St. Thomas II cold cristalloid cardioplegia via antegrad. When it was planned

Complete Arterial Revascularisation in Elder Patients 19

to perform 2 distal anostomosis, hypothermia of 28-30 C ∞ , and for 3 or more distal anostomosis a hypothermia of 25 C ∞ was applied. Distal anostomosis were done with continuous suturation using 7/0 prolene (ethicon LTD. UK) sutures. LITA was generally anostomed to LAD with end-to-side technique. Proximal anostomosis were performed using 7/0 prolene sutures to the ascending aorta after removing X-clamp.

The cases for whom RA was used were given oraldiltiazem postoperatively and it was continued for 1 year. Nifedipine or only nitratlar were used when diltiazem was contraindicated. All of the patients were begun to take ASA as an antiaggregant in the absence of any contrindication. Patients were evaluated with coronary angiagrapy three month later and then once in a year. In this period patient who had angina underwent directly a coronary angiagrapy.

RESULTS

For 62 patients, LITA was anostomosed to LAD insitu. RITA was used for 16 patients. 73 RA grafts were harvested from 63 patients. Bilateral RA harvestin was performed for 10 patients. Totally 85 distal anostomoses were done using RA grafts. Patients according to distal anostomoses and grafts are seen in Table-2. Coronary angiography was performed on 90th day and then 1 and 2 years later (figure 1-4). The results of coronary angiography were seen in Table 3. There were no complication. The patency rate was 100% according to the coronary angiography on 90th day. The coronary angiographies, performed in 16+2 months on average, revealed occlusion of 1 LITA (patency: %98.2, occlusion rate: % 1.8), 1 RITA (patency: %93.4, occlusion rate: % 6.6), 3 RA (patency: %93.2, occlusion rate: %6.8).

DISCUSSION

In 1967 Rene Favaloro from Cleveland Clinic was the first who performed CABG by anostomosing a saphenous vein graft to the RCA. s (2). Kolesov and Green were anostomosed

20 Complete Arterial Revascularisation in Elder Patients

Table 2. The grafts according distal anastomo

Graft Coronary Artery Number LİMA -(in-situ) 65 LAD 62 DI 3 OMI 1 -Distal anastomosis 66 RIMA 15 -İn-situ 15 İn-situ 80 -İn-situ 64 -Free 7 OMI 3 OM2 3 OM2 3 CAPd 2 -Distal anastomosis 16 RA DI 1 OD 12 00 OM1 4 02 Sequential anastomosis 8 1 FilMA-free 12 1 I-RM 1 1 I-RA 18 1 I-IMA-frei 18 1	Table 2. The grans according distar anastomosis					
LAD 62 D1 3 OM1 1 1-Distal anastomosis RIMA 5 -İn-situ 66 RIMA 5 -İn-situ 7 ACA 6 -Free 7 OM1 3 OM2 3 RCAPd 2 -Distal anastomosis 16 RA LAD 73 OM2 3 RCAPd 2 -Distal anastomosis 16 RA LAD 73 D1 1 OD 12 OM1 4 OM2 24 CXPI 13 RCAKr 7 RCAPd 8 RCAPI 14 OM2 24 CXPI 3 RCAKr 7 RCAPd 8 RCAPI 14 OM2 24 CXPI 3 RCAKr 7 RCAPd 8 RCAPI 14 OM2 24 CXPI 3 RCAKr 7 RCAPD 1 RCAKr 7 RCAPD 1 10 Sequential anastomosis 12 -LİMA 10 Squential anastomosis 12 -LİMA 10 Squential anastomosis 12 -LİMA 10 CAP-D1 1 -RA 10 Squential anastomosis 12 -LİMA 10 CAP-CAPD 1 -RA 12 OM2-RCAPD 1 -RA 12 OM2-RCAPD 3 OM2-RCAPD 3 OM1 2 OM2-RCAPD 3 OM1 2 OM2-RCAPD 3 CAP1 2 OM2-RCAPD 3 OM1 2 OM2-RCAPD 3 OM1 2 OM2 2 -LİMA-RA 13 OM1 2 OM2 2 D1-OM2 1 OM1 2 OM2 3 CXPI 2 D1-OM2 3 CXPI 2 D1-OM2 1 OM1 2 OM2 3 CXPI 2 D1-OM2 1 OM1 2 OM2 3 CXPI 2 D1-OM2 1 OM1 2 OM2 3 CXPI 2 D1-OM2 1 OM1 2 OM2 - CAPD 1 CAP1 1 CA			Coronary Artery			
D1 3 OM1 1 -Distal anastomosis 66 RIMA 15 -In-situ 8 LAD 2 -Free 7 OM1 3 OM2 3 RCAPd 2 -Distal anastomosis 16 RA LAD 73 D1 1 0 OD 12 0 OM1 4 0 OD 12 0 OM1 4 0 OD 12 0 OM1 4 0 OM2 24 0 CXPI 13 8 RCART 7 8 RCAPI 14 14 OM2-RCAPD 1 1 -Distal anastomosis 12 1 Sequential anastomosis 12 1 -LIMA IAD-LAD 1 -RA 10 1 -RA 10 1 -RA <td>LİM</td> <td>A -(in-situ)</td> <td></td> <td>65</td>	LİM	A -(in-situ)		65		
OM1 1 -Distal anastomosis 66 RIMA 15 -İn-situ 8 LAD 2 RCA 6 -Free 7 OM1 3 OM2 3 RCAPd 2 -Distal anastomosis 16 RA LAD 3 OD 12 01 OD 12 041 4 OD 12 041 4 OD 12 041 4 OD 12 041 4 OD 12 041 4 OD 12 041 4 OM2 24 041 4 OM2 8 8 8 Stata anastomosis 12 14 15 Stata anastomosis 12 14 15 ADD-LAD 1 15 16 -LİMA LAD-LAD 1 16 -RA 10 10 16 16 </td <td></td> <td></td> <td>LAD</td> <td>62</td>			LAD	62		
-Distal anastomosis 66 RIMA 15 -İn-situ 8 LAD 2 RCA 6 -Free 7 0M1 3 0M2 3 RCAPd 2 -Distal anastomosis 16 RA LAD 73 0M2 3 RCAPd 2 -Distal anastomosis 16 RA 01 1 0D 12 0M1 4 0D2 24 CXPI 13 RCAKr 7 RCAPd 8 RCAPI 14 2 -Distal anastomosis 12 -LİMA LAD-LAD 1 -RA 10 Sequential anastomoses 12 -LİMA 12 -DI-OM1 3 D1-OM1 3 D1-OM2 4 0M1-CXPI 2 0M2-RCAPD 1 -RA 12 -LİMA-RIMA 5 OM1 3 OM2-RCAPD 3 -LİMA-RIMA 5 OM1 3 OM2 3 CAPI 3 -LİMA-RIMA 15 OM1 3 OM2 3 CXPI 3 -LİMA-RIMA 15 OM1 2 OM2 3 CXPI 3 -LÌMA-RIMA 15 OM1 2 OM2 3 CXPI 2 OM2 3 CXPI 2 D1-OM2 1 -LÌMA-RIMA 15 OM1 2 OM2 3 CXPI 2 D1-OM2 1 -LÌMA-RIMA 15 OM1 2 OM2 3 CXPI 2 D1-OM2 1 -LÌMA-RIMA 15 OM1 2 OM2 3 CXPI 2 D1-OM2 1 OM1 2 OM2 3 CXPI 2 D1-OM2 1 OM1 2 OM2 3 CXPI 2 D1-OM2 1 OM1 2 OM2 - CAPD 1 -LÌMA-RIMA 15 OM1 2 OM2 - CAPD 2 D1-OM2 1 OM1 2 OM2 - CAPD 2 D1-OM2 1 OM1 2 OM2 - CAPD 2 D1-OM2 1 OM1 2 OM2 - CAPD 2 D1-OM2 1 OM1 2 OM2 - CAPD 2 D1-OM2 1 OM1 2 OM2 - CAPD 2 D1-OM2 1 OM1 2 OM2 - CAPD 2 D1-OM2 1 OM1 2 OM2 - CAPD 2 CAPD			D1	3		
RIMA 15 -İn-situ 8 LAD 2 RCA 6 -Free 7 OM1 3 OM2 3 RCAPd 2 -Distal anastomosis 16 RA LAD 73 D1 1 OD 12 OM1 4 OD2 24 CXPI 13 RCART 7 RCARD 8 RCART 7 RCART 7 RCART 7 RCART 7 RCART 7 RCART 7 RCART 7 RCART 7 RCART 7 RCART 7 RCART 7 RCART 7 RCART 7 RCART 13 Bilateral RA 10 Sequential anastomoses 12 -LİMA 14 LAD-LAD 1			OM1	1		
-İn-situ LAD 2 RCA 6 -Free 7 OM1 3 OM2 3 RCAPd 2 -Distal anastomosis 6 RA LAD 73 D1 1 OD 12 OM1 4 OM2 24 CAPI 13 RCAKr 7 RCAPd 8 RCAPI 14 OM2 24 CXPI 13 RCAKr 7 RCAPd 8 RCAPI 14 - 2 -Distal anastomosis 5 Bilateral RA 10 Sequential anastomoses 12 -LİMA LAD-LAD 1 LAD-LAD 1 -RIMA-free 12 -LİMA 10 Sequential anastomoses 22 -LİMA 10 Sequential anastomose 12 -LİMA 10 Sequential anastomose 12 -LİMA 10 OM2-RCAPD 3 -Distal anastomose 24 OM2-RCAPD 3 -Distal anastomose 24 OM2-RCAPD 3 -Distal anastomose 24 OM2-RCAPD 3 -Distal anastomose 24 OM1-CXPI 2 OM2-RCAPD 3 -Distal anastomose 24 OM1-CXPI 2 OM2-RCAPD 3 -Distal anastomose 24 OM1-CXPI 2 OM2-RCAPD 3 -Distal anastomose 13 CXPI 3 OM1 3 OM2 2 -LİMA-RIMA 13 OM2 2 -LİMA-RIMA 13 OM2 2 -LİMA-RIMA 13 OM1 2 OM2 3 CXPI 2 DI-OM2 1 OM1-RCAPD 2 OM2-RCAPD 3 -LÌMA-RIMA 13 OM2 2 -LÌMA-RIMA 13 OM2 2 -LÌMA-RIMA 13 OM2 2 -LÌMA-RIMA 13 OM2 2 -LÌMA-RIMA 13 OM1 2 OM2 3 CXPI 2 DI-OM2 1 OM1-RCAPD 2 OM2-RCAPD 3 -LÌMA-RIMA 13 OM2 2 -LÌMA-RIMA 13 OM2 2 -LÌMA-RIMA 13 OM2 2 -LÌMA-RIMA 13 OM2 2 -LÌMA-RIMA 13 OM2 2 -LÌMA-RIMA 13 OM2 2 -LÌMA-RIMA 13 OM2 2 -LÌMA-RIMA 13 OM2 2 -LÌMA-RIMA 13 OM2 2 -LÌMA-RIMA 13 OM2 2 -LÌMA-RIMA 13 OM2 2 -LÌMA-RIMA 13 OM2 2 -LÌMA-RIMA 13 OM2 2 -LÌMA-RIMA 13 OM2 2 -LÌMA-RIMA 14 		-Distal anastomosis		66		
LAD 2 RCA 6 -Free 7 0M1 3 0M2 3 RCAPd 2 -Distal anastomosis 6 RA LAD 73 D1 1 0D 12 0M1 4 0D 22 0M1 4 0M2 24 CXPI 13 RCAKr 7 RCAPd 8 RCAPI 14 2 -Distal anastomosis 85 Bilateral RA 0 Sequential anastomoses 12 -LİMA LAD-LAD 1 CAPI 14 2 -Distal anastomoses 12 -LİMA 10 -RA 12 -RA 10 Sequential anastomoses 12 -LİMA 2 -LİMA 12 -RA 12 0M2-RCAPD 3 -Distal anastomosis 24 Composit grafts 18 -LİMA-RİMA 5 0M1 3 0M2 2 -LİMA 5 M1-0M2 4 0M1-CXPI 2 0M2-RCAPD 3 -Distal anastomosis 24 Composit grafts 18 -LİMA-RİMA 5 0M1 3 0M2 2 -LİMA-RİMA 12 0M2 2 -LİMA-RİMA 13 0M1 2 0M2 2 -LİMA-RİMA 13 0M1 2 0M2 2 -LİMA-RİMA 13 0M1 2 0M2 3 CXPI 2 D1-0M2 1 0M1 2 0M2 3 CXPI 2 D1-0M2 1 0M1-RCAPD 2 0M2 3 CXPI 2 D1-0M2 1 0M1-RCAPD 2 0M1-RCAPD 3 0M1-RCAPD 2	RIM	А		15		
RCA 6 -Free 7 OM1 3 OM2 3 RCAPd 2 -Distal anastomosis 16 RA LAD 73 D1 1 ODD 12 OM1 4 OM2 24 CXPI 13 RCAKr 7 RCAPd 8 RCAPI 14 OM2 24 CXPI 13 RCAKr 7 RCAPd 8 RCAPI 14 OM2 25 Bilateral RA 10 Sequential anastomoses 12 -LIMA LAD-LAD 1 LAD-D1 1 1 -RA 11 1 OM2-RCAPD 3 1 OM2-RCAPD 3 1 OM2-RCAPD 3 1 OM1-CXPI 2 1 OM2 2 1 IMA-RIMA 5 1		-İn-situ		8		
-Free 7 OM1 3 OM2 3 RCAPd 2 -Distal anastomosis 16 RA LAD 73 D1 1 OD 12 OM1 4 OM2 24 CXPI 13 RCAKr 7 RCAPd 8 RCAPI 14 OM2 24 CXPI 13 RCAKr 7 RCAPd 8 RCAPI 14 OM2 24 CXPI 13 RCAPI 14 OM2 8 RCAPI 14 LAD-D1 1 -RIMA LAD-LAD LAD-D1 1 -RIMA D1-OM1 OM1-CXPI 2 OM2-RCAPD 3 -Distal anastomosis 24 Composit grafts 18 -LİMA-RIMA 5 OM1 3 OM2			LAD	2		
OM1 3 OM2 3 RCAPd 2 -Distal anastomosis 16 RA LAD 73 D1 1 OD 12 OM1 4 OM2 24 CAPI 13 RCAKr 7 RCARd 8 RCAPI 14 OM2 24 CXPI 13 RCAKr 7 RCAPd 8 RCAPI 14 OM2 24 CXPI 13 RCAPI 14 Sequential anastomosis 12 -LİMA LAD-LAD 1 -RA 11 -RA 11 OM1-CXPI 2 OM2-RCAPD 3 -Distal anastomosis 24 Composit grafts 18 -LİMA-RIMA 5 OM1 2 OM2 2 -LİMA-RA 13 OM2 3			RCA	6		
OM2 3 RCAPd 2 -Distal anastomosis 16 RA LAD 73 D1 1 OD2 24 OM1 4 OM2 24 CXPI 13 RCAKr 7 RCAKr 7 RCAPd 8 RCAPI 14 OM2 24 CXPI 13 RCAKr 7 RCAPd 8 RCAPI 14 OM2-RCAPD 1 -RA 10 Sequential anastomosis 12 -LİMA-free 01-OM1 3 OM1-CXPI 2 1 -RA 11 3 OM1-CXPI 2 1 OM2-RCAPd 3 3 OM2 2 1 -LİMA-RIMA 5 1 OM1 2 1 OM2 2 2 -LİMA-RA 13 1 OM2		-Free		7		
RA ICAPd 2 -Distal anastomosis IG RA LAD 73 D1 1 OD 12 OM1 4 OM2 24 CXPI 13 RCAKr 7 RCAPd 8 RCAPI 14 0 2 -Distal anastomosis 85 Bilateral RA 10 Sequential anastomoses 12 -LİMA LAD-LAD 1 LAD-D1 1 -RİMA-free 0M2-RCAPD 1 -RA 10 3 OM1-CXPI 2 0M2-RCAPD 3 -Distal anastomosis 24 0M1-CXPI 2 OM1-CXPI 2 0M2-RCAPd 3 -Distal anastomosis 24 0M1-CXPI 2 Composit grafts 18 1 3 -LİMA-RİMA 5 0M1 3 OM2 2 0M2 3 2 OM1 2 3			OM1	3		
-Distal anastomosis 16 RA LAD 73 D1 1 OD 12 OM1 4 OM2 24 CxPI 13 RCAKr 7 RCARd 7 RCAPd 8 RCAPI 14 0 2 -Distal anastomosis 85 Bilateral RA 10 Sequential anastomoses 12 -LİMA LAD-LAD 1 LAD-D1 1 -RİMA-free 0M2-RCAPD 1 -RA 10-OM1 3 OM1-CXPI 2 0M2-RCAPD 3 -Distal anastomosis 24 0M1-CXPI 2 OM1-CXPI 2 0M2-RCAPD 3 -Distal anastomosis 24 0M1-CXPI 2 Composit grafts 18 1 3 -LİMA-RÂ 5 0M1 3 OM2 2 0M2 3 2 -LİMA-RÂ 1 2 0M			OM2	3		
RA LAD 73 DI 1 OD 12 OM1 4 OM2 24 CxPI 13 RCAKr 7 RCAPd 8 RCAPd 8 RCAPI 14 Poistal anastomosis 85 Bilateral RA 10 Sequential anastomoses 12 -LİMA LAD-LAD 1 LAD-D1 1 -RA 0M2-RCAPD 1 -RA D1-OM1 3 D1-OM2 4 0M1-CXPI 2 OM2-RCAPD 3 3 OM2-RCAPd 3 3 OM1-CXPI 2 0 3 OM2-RCAPd 3 3 3 OM2 2 3 3 3 OM2 3 3 3 3 OM2 3 3 3 3 OM2 2 3 3 3 OM2 3 3 3			RCAPd	2		
D1 1 OD 12 OM1 4 OM2 24 CxPI 13 RCAKr 7 RCAPd 8 RCAPI 14 Poistal anastomosis 85 Bilateral RA 10 Sequential anastomoses 12 -LİMA LAD-LAD 1 LAD-D1 1 -RA 0M2-RCAPD 1 -RA D1-OM1 3 D1-OM2 4 0M1-CXPI 2 OM2-RCAPD 3 3 3 OM2-RCAPD 3 3 3 OM2-RCAPD 3 3 3 OM1-CXPI 2 3 3 OM2-RCAPd 3 3 3 OM2 3 3 3 OM2 3 3 3 OM2 3 3 3 OM2 2 3 3 OM2 2 3 3 OM2 3 3 <td></td> <td>-Distal anastomosis</td> <td></td> <td>16</td>		-Distal anastomosis		16		
OD 12 OM1 4 OM2 24 CxPI 13 RCAKr 7 RCAPd 8 RCAPI 14 Poistal anastomosis 85 Bilateral RA 10 Sequential anastomoses 12 -LİMA LAD-LAD 1 LAD-D1 1 -RA 0M2-RCAPD 1 -RA D1-OM1 3 D1-OM2 4 0M1-CXPI 2 OM2-RCAPd 3 3 OM2-RCAPd 3 3 3 OM2-RCAPd 3 3 3 OM2-RCAPd 3 3 3 OM2-RCAPd 3 3 3 OM2-RCAPd 3 3 3 OM2 OM1 3 3 OM2 2 3 3 3 OM2 2 3 3 3 OM2 2 3 3 3 OM2 3 3 <td< td=""><td>RA</td><td></td><td>LAD</td><td>73</td></td<>	RA		LAD	73		
OM1 4 OM2 24 CxPI 13 RCAKr 7 RCAPd 8 RCAPI 14 -Distal anastomosis 85 Bilateral RA 10 Sequential anastomoses 12 -LİMA LAD-LAD 1 -RIMA-free 0M2-RCAPD 1 -RA 0M2-RCAPD 1 -RA 01-OM1 3 D1-OM2 4 0M1-CXPI 2 OM2-RCAPD 3 3 D1-OM2 4 0M1-CXPI 2 OM2-RCAPd 3 3 3 -Distal anastomosis 24 24 Composit grafts 18 13 -LİMA-RİMA 5 3 OM1 3 24 Composit grafts 13 3 OM2 3 3 3 OM2 3 3 3 OM2 3 3 3 OM2 3 3 3 <td< td=""><td></td><td></td><td>D1</td><td>1</td></td<>			D1	1		
OM2 24 CxPl 13 RCAKr 7 RCAPd 8 RCAPI 14 -Distal anastomosis 85 Bilateral RA 10 Sequential anastomoses 12 -LİMA LAD-LAD 1 -RİMA-free 0M2-RCAPD 1 -RA D1-OM1 3 D1-OM2 4 0M1-CxPI 2 OM2-RCAPD 3 3 D1-OM2 4 0M1-CxPI 2 OM2-RCAPd 3 3 3 OM2-RCAPd 3 3 3 -Distal anastomosis 24 3 3 -Distal anastomosis 24 3 3 -Distal anastomosis 24 3 3 OM2 2 3 3 3 OM2 2 3 3 3 OM2 3 3 3 3 OM2 3 3 3 3 OM2 3 3 3			OD	12		
CxPl 13 RCAKr 7 RCAPd 8 RCAPd 14 RCAPI 14 -Distal anastomosis 85 Bilateral RA 10 Sequential anastomoses 12 -LİMA LAD-LAD 1 LAD-D1 1 -RİMA-free 0M2-RCAPD 1 -RA D1-OM1 3 D1-OM2 4 0M1-CxPI 2 OM2-RCAPd 3 3 D1-OM2 4 0M1-CxPI 2 OM2-RCAPd 3 3 3 OM2-RCAPd 3 3 3 OM2-RCAPd 3 3 3 OM2-RCAPd 3 3 3 OM2-RCAPd 3 3 3 OM2 2 3 3 OM2 2 3 3 OM2 3 3 3 OM2 3 3 3 OM2 3 3 3 OM2 <td< td=""><td></td><td></td><td>OM1</td><td>4</td></td<>			OM1	4		
RCAKr 7 RCAPd 8 RCAPI 14 -Distal anastomosis 85 Bilateral RA 10 Sequential anastomoses 12 -LİMA LAD-LAD 1 LAD-D1 1 -RİMA-free 0M2-RCAPD 1 -RA D1-OM1 3 D1-OM2 4 0M1-CXPI 2 OM2-RCAPD 3 3 OI-OM2 4 0M1-CXPI 2 OM2-RCAPd 3 3 OD1-OM2 4 0M1-CXPI 2 OM2-RCAPd 3 3 3 OM2-RCAPd 3 3 3 OM2-RCAPd 3 3 3 OM2-RCAPd 2 3 3 OM2 2 3 3 3 OM2 3 3 3 3 OM2 3 3 3 3 OM2 3 3 3 3 OM2 3 3 3 3			OM2	24		
RCAPd 8 RCAPl 14 RCAPl 14 RCAPl 1 2 -Distal anastomosis 85 Bilateral RA 10 Sequential anastomoses 12 -LİMA LAD-LAD 1 LAD-D1 1 -RİMA-free 0M2-RCAPD 1 -RA 01-OM1 3 D1-OM1 3 1 OM1-CXPI 2 0M2-RCAPD 3 -Distal anastomosis 24 1 Composit grafts 18 1 -LİMA-RİMA 5 1 OM1 3 0M2 2 OM1 3 0M2 2 OM1 3 0M2 2 OM1 3 0M2 3 OM2 3 3 3 OM2 3 3 3 OM2 3 3 3 OM2 3 3 3 OM2 3 3 3 OM2			CxPl	13		
RCAPI 14 -Distal anastomosis 85 Bilateral RA 10 Sequential anastomoses 12 -LİMA LAD-LAD 1 LAD-D1 1 -RİMA-free 0M2-RCAPD 1 -RA D1-OM1 3 D1-OM2 4 0M1-CxPI 2 OM2-RCAPd 3 1 -Distal anastomosis 24 24 Composit grafts 18 1 -LİMA-RİMA 5 3 OM1 3 0M2 2 OM1 3 2 3 OM2 2 1 3 OM1 3 3 3 OM2 2 2 3 OM1 3 3 3 OM2 3 3 3 OM2 3 3 3 OM2 3 3 3 OM2 3 3 3 OM2 3 3 3 OM2 3			RCAKr	7		
-Distal anastomosis 85 Bilateral RA 10 Sequential anastomoses 12 -LİMA LAD-LAD 1 LAD-D1 1 -RİMA-free 0M2-RCAPD 1 -RA D1-OM1 3 D1-OM2 4 0M1-CXPI 2 OM2-RCAPd 3 3 -Distal anastomosis 24 24 Composit grafts 18 18 -LİMA-RİMA 5 0M1 3 OM1 3 20 2 -LİMA-RA 13 2 2 OM1 3 2 2 OM1 3 2 2 OM1 3 2 2 -LİMA-RA 13 2 2 OM2 3 2 3 CXPI 2 2 3 OM2 3 2 3 OM2 3 2 3 OM2 3 2 3 OM2 3 2 3 <td></td> <td></td> <td>RCAPd</td> <td>8</td>			RCAPd	8		
-Distal anastomosis 85 Bilateral RA 10 Sequential anastomoses 12 -LİMA LAD-LAD 1 LAD-D1 1 -RİMA-free 0M2-RCAPD 1 -RA D1-OM1 3 OM1-CXPI 2 0M2-RCAPd 3 OM2-RCAPd 3 3 3 OM2-RCAPd 3 3 3 OM1-CXPI 2 0M2-RCAPd 3 OM2-RCAPd 3 3 3 OM2-RCAPd 3 3 3 OM2-RCAPd 3 3 3 OM2-RCAPd 3 3 3 OM2-RCAPd 3 3 3 OM2-RCAPd 3 3 3 OM2 2 3 3 OM2 3 3 3 OM2 3 3 3 OM2 3 3 3 OM2 3 3 3 OM2 3 3 3 OM2			RCAPI	14		
Bilateral RA 10 Sequential anastomoses 12 -LİMA LAD-LAD 1 LAD-D1 1 -RİMA-free 0M2-RCAPD 1 -RA D1-OM1 3 D1-OM2 4 0M1-CxP1 2 OM2-RCAPd 3 10 10 -RA D1-OM2 4 10 OM1-CxP1 2 0M2-RCAPd 3 OD4-RCAPd 3 10 10 OM2-RCAPd 3 10 10 10 OM2-RCAPd 3 10 10 10 10 OM2-RCAPd 3 10 1				2		
Sequential anastomoses 12 -LİMA LAD-LAD 1 LAD-D1 1 -RİMA-free 0M2-RCAPD 1 -RA D1-OM1 3 OM1-CXPI 2 0M2-RCAPd 3 OM2-RCAPd 3 3 D1-OM2 4 0M1-CXPI 2 OM2-RCAPd 3 3 -Distal anastomosis 24 24 Composit grafts 18 18 -LİMA-RİMA 5 0M1 3 OM2 2 2 3 OM2 3 0M2 2 -LİMA-RA 13 0M2 3 OM2 3 0M2 3 OM2 3 0M2 3 OM2 3 3 3 OM2 3 3 3 OM2 1 0M1 2 OM2 3 3 3 OM2 3 3 3 OM2 3 3 3 OM2		-Distal anastomosis		85		
Sequential anastomoses 12 -LİMA LAD-LAD 1 LAD-D1 1 -RİMA-free 0M2-RCAPD 1 -RA D1-OM1 3 OM1-CXPI 2 0M2-RCAPd 3 OM2-RCAPd 3 3 D1-OM2 4 0M1-CXPI 2 OM2-RCAPd 3 3 -Distal anastomosis 24 24 Composit grafts 18 18 -LİMA-RİMA 5 0M1 3 OM2 2 2 3 OM2 3 0M2 2 -LİMA-RA 13 0M2 3 OM2 3 0M2 3 OM2 3 0M2 3 OM2 3 3 3 OM2 3 3 3 OM2 1 0M1 2 OM2 3 3 3 OM2 3 3 3 OM2 3 3 3 OM2	Bilat	eral RA		10		
-LİMA LAD-LAD 1 LAD-D1 1 -RİMA-free 0M2-RCAPD 1 -RA D1-OM1 3 D1-OM2 4 OM1-CXPI 2 OM2-RCAPd 3 -Distal anastomosis 24 Composit grafts 18 -LİMA-RİMA 5 OM1 3 OM2 2 -LİMA-RA 13 OM2 3 CM1 2 OM2 3 CXPI 2 D1-OM2 1 OM1-RCAPD 2 OM1-RCAPD 3	Sequ	ential anastomoses		12		
-RİMA-free OM2-RCAPD 1 -RA D1-OM1 3 D1-OM2 4 OM1-CxPl 2 OM2-RCAPD 3 -Distal anastomosis 24 Composit grafts 18 -LİMA-RİMA 5 OM1 3 OM2 2 -LİMA-RA 13 OM2 3 CXPI 2 OM2 3 CXPI 2 D1-OM2 1 OM1 2 OM2 3 CXPI 2 OM2 3 CXPI 2 OM2 3 CXPI 2 OM1-OM2 1 OM1-RCAPD 2 OM1-RCAPD 3 OM2-RCAPD 3	1		LAD-LAD	1		
-RA D1-OM1 3 D1-OM2 4 OM1-CxPI 2 OM2-RCAPd 3 -Distal anastomosis 24 Composit grafts 18 -LİMA-RİMA 5 OM1 3 OM2 7 -LİMA-RİMA 5 OM1 3 OM2 2 -LİMA-RİMA 5 OM2 3 OM2 3 OM2 3 OM2 3 OM2 3 OM2 3 OM2 3 OM2 3 OM2 3 OM2 3 OM2 3 OM2 3 OM2 3 OM1-OM2 1 OM1-RCAPD 2 OM2-RCAPD 3			LAD-D1	1		
-RA D1-OM1 3 D1-OM2 4 OM1-CxPl 2 OM2-RCAPd 3 -Distal anastomosis 24 Composit grafts 18 -LİMA-RİMA 5 OM1 3 OM2 2 -LİMA-RA 13 OM2 3 OM2 3 OM2 3 OM2 3 OM2 3 OM2 3 OM2 3 OM2 3 OM2 3 OM2 3 OM2 3 OM2 3 OM2 3 OM1-OM2 1 OM1-RCAPD 2 OM2-RCAPD 3		-RİMA-free				
D1-OM1 3 D1-OM2 4 OM1-CxPl 2 OM2-RCAPd 3 -Distal anastomosis 24 Composit grafts 18 -LİMA-RİMA 5 OM1 3 OM2 2 -LİMA-RA 13 OM2 3 CM2 3 CxPl 2 D1-OM2 1 OM1-RCAPD 2 OM2-RCAPD 3			OM2-RCAPD	1		
D1-OM2 4 OM1-CxPl 2 OM2-RCAPd 3 -Distal anastomosis 24 Composit grafts 18 -LİMA-RİMA 5 OM1 3 OM2 2 -LİMA-RA 13 OM2 3 CxPl 2 D1-OM2 1 OM1-RCAPD 2 OM2-RCAPD 3		-RA				
OM1-CxPl 2 OM2-RCAPd 3 -Distal anastomosis 24 Composit grafts 18 -LİMA-RİMA 5 OM1 3 OM2 2 -LİMA-RA 13 OM2 3 CM2 3 CXPl 2 D1-OM2 1 OM1-RCAPD 2 OM2-RCAPD 3			D1-OM1	3		
OM2-RCAPd 3 -Distal anastomosis 24 Composit grafts 18 -LİMA-RİMA 5 OM1 3 OM2 2 -LİMA-RA 13 OM1 2 OM2 3 CXPI 2 D1-OM2 1 OM1-RCAPD 2 OM2-RCAPD 3			D1-OM2	4		
OM2-RCAPd 3 -Distal anastomosis 24 Composit grafts 18 -LİMA-RİMA 5 OM1 3 OM2 2 -LİMA-RA 13 OM1 2 OM2 3 CXPI 2 D1-OM2 1 OM1-RCAPD 2 OM2-RCAPD 3			OM1-CxPl	2		
Composit grafts 18 -LİMA-RİMA 5 OM1 3 OM2 2 -LİMA-RA 13 OM1 2 OM1 2 OM2 3 CxPl 2 D1-OM2 1 OM1-RCAPD 2 OM2-RCAPD 3			OM2-RCAPd			
-LİMA-RİMA 5 OM1 3 OM2 2 -LİMA-RA 13 OM1 2 OM2 3 CxPl 2 D1-OM2 1 OM1-RCAPD 2 OM2-RCAPD 3		-Distal anastomosis		24		
-LİMA-RİMA 5 OM1 3 OM2 2 -LİMA-RA 13 OM1 2 OM2 3 CxPl 2 D1-OM2 1 OM1-RCAPD 2 OM2-RCAPD 3	Com	posit grafts		18		
OM2 2 -LİMA-RA 13 OM1 2 OM2 3 CxPl 2 D1-OM2 1 OM1-RCAPD 2 OM2-RCAPD 3				5		
OM2 2 -LİMA-RA 13 OM1 2 OM2 3 CxPl 2 D1-OM2 1 OM1-RCAPD 2 OM2-RCAPD 3			OM1	3		
OM1 2 OM2 3 CxPl 2 D1-OM2 1 OM1-RCAPD 2 OM2-RCAPD 3			OM2			
OM1 2 OM2 3 CxPl 2 D1-OM2 1 OM1-RCAPD 2 OM2-RCAPD 3						
OM2 3 CxPl 2 D1-OM2 1 OM1-RCAPD 2 OM2-RCAPD 3		-LİMA-RA		13		
OM2 3 CxPl 2 D1-OM2 1 OM1-RCAPD 2 OM2-RCAPD 3			OM1	2		
CxPl 2 D1-OM2 1 OM1-RCAPD 2 OM2-RCAPD 3			OM2			
D1-OM21OM1-RCAPD2OM2-RCAPD3						
OM1-RCAPD 2 OM2-RCAPD 3						
OM2-RCAPD 3				2		
				1 0005		

Volume 9, Number 1, 2005

Graft		Results	
	Number	Occlusion	% Patency rate
LİMA	53	1	98.2 (LAD)
RİMA	15	1	93.4 (RCA)
RA	44	3	93.2 (RCA,
RCA,OM1)			

LITA to LAD, so the thought of direct revascularisation came true. (3). In early postoperative period, the patency has been associated with the preparation of the graft, the pathology of the coronary arteries and operative procedure while in late postoperative period (5 years later) it has been associated with the origin of graft (4-5).

Although it is getting prepared easily and although its implantation is easy, the early, mid and late period patency rates of saphenous vein graft, which was used largely untill 1980s, are not satisfactory. Saphenous vein grafts occluded in early postoperative period and 5-8% of them get occluded a few months later. Later, the possibility of occlusion is 2-4% and 10 years later 50% of them get occluded (6).

Till 1980s, LITA was not used widely because of longer time of harvesting according to the other grafts, difficulty in anostomosing technique and the thought that its flow is not enough to supply satisfactory blood to the coronary arteries. In 1980s after exploring its higher patency in both early and late postoperative period, in 1990s it became most widely used graft. (7). As the most ideal graft of CABG, patency of LITA is 95% in10 years and 90% in 15 years. RITA is the second after LITA. (8). Our study revealed a LITA patency of 98,2% and a RITA patency of 93,4%. In addition, using more than one arterial graft reduces the risk of reoperation and enhances the survival. (9-10).

RA graft was firstly used by Carpentier in 1973 (11). But, it was seen that the rate of occlusion after 1 year was 64%. So, it was not used till 1990s. And the histological examination of occluded RA revealed thickening of subintimal layer and loss of media layer. In 1992 Acar et al. reported their 10-year study about RA (12). Coronary angiagrapy that performed 15 years later revealed good patency. Calafiore et al. (13) reported the RA early patency as 100% and

late patency as 94%. Literatures from different parts of the world indicates that RA is the most popular graft of decade. (14). In literatures its early and late patency has been reported between 91.6% -99% (15). In our follw up periods, we have determined its patency as 93.2%. From the wiev of surgery RA is a convenient graft; because it is easy to harvest, it can be get ready at the same time with LITA, its wall is thick and radius is large and these simplifies anostomosing it to a coronary artey, it is long enough to perform a sequential anastomosis. Sternal injury due to harvesting of bilateral ITA causes no complication. It can be used as a single or T or Y graft and the clinical an angiographic results of these are the same (16-17).

Our study revealed an early late (16+2 months on average) patency rate as 93.2%. 3 of them got occluded 2 of which was anostomosed to RCA and 1 of to CxOM1. 12 LIMA-RA was used as T and Y composite graft. Bilateral RA grafts were used in 10 patients. Incidences of MI and low CO was low. These results emphasize the safety of RA as both single and composite graft.

Cardiac events happening in the late period are thought to be associated with patency. A study by Loop et al. revealed a significant superiority in the meaning of survival and other cardiac events for the cases that got ITA. So, the risk of annually death is 1.6, risk of MI is 1.4, risk of cardiac reoperation is 2, and the risk of hospitalisation due to the other cardiac events is 1.25 and risk of whole cardiac event is 1,27 times higher for the patients for whom ITA is not used (18).

Calafiore et al. (19) were reported the early and late patency of LITA-RITA as 100% while Tatoulis et al. reported free RITA patency 94.5% for 41.5 month on average. The use of both ITA grafts reveals a patency of 97.5% for 9 years and 98% for 17+4 months on average, so it supplies higher clinical benefits.

Tatoulis et al. (17) reported that the late patency of arterial grafts are excellent and they showed that this is associated with the sort of graft, the anostomosed coronary artery and the stenosis rate of native coronary artery.

Koşuyolu Heart Journal

Complete Arterial Revascularisation in Elder Patients 21



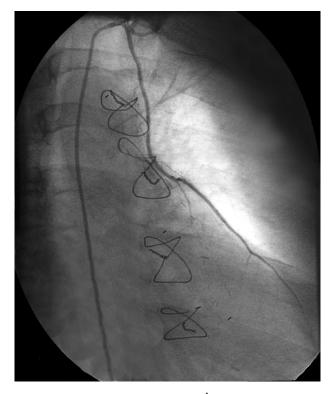

Figure 1: Postop. first year, LİMA-LAD.



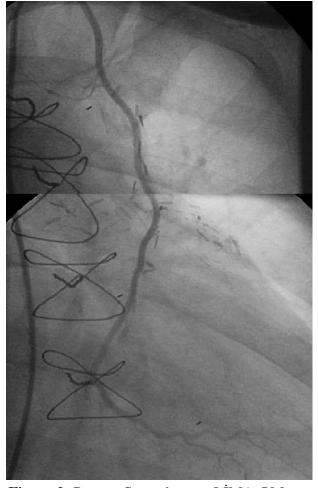

Figure 2: Postop. Second years, LİMA-OM.



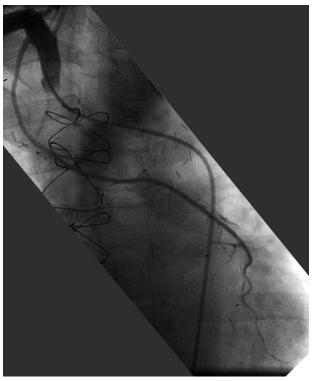

Figure 3: Postop. Second years RIMA-LAD.



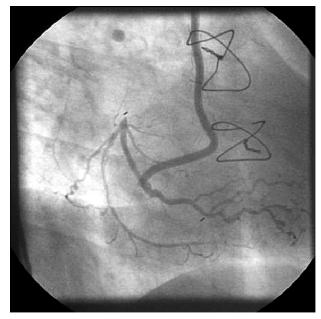

Figure 4: Postop. Second years RA –OM.

The more stenosis in the native coronary artery means the higher arterial graft patency. For this, the thereshold stenosis is 60 % for LIMA and RITA. It is 80% for RA probably because of thicker muscular wall it has. (19).

Cosgrove et al. performed a study about the use of Bilateral IMA with 338 patients. They

looked it it increases the surgical risk or not. They declared that use of bilateral IMA slightly increases the mortality (20). As a result of bilateral IMA harvesting, there happens avascularisation on the sternal wall and it causes wound healing problems. So, these authors reported 0 % sternal wound infection for the patients with only SVG, 0.3% sternal infection for 1 ITA and 2,4% sternal infection for bilateral ITA. In the same study, Cosgrove reported that the other indicator of wound infection is DM and the infection rate for the patients who were diabetic and had bilateral ITA was 16.7% while it was 0.7% for the patients who were not diabetic but had bilateral ITA. We performed 10 CABG by using bilateral ITA and there were no sternal wound infection.

As a result, we performed 65 complete myocardial revascularisation by using arterial grafts. The mean followed up period was 17.6 ± 7.3 months. None of the patients required reoperation. 1 case required PTCA in early period. We think that, for the elder population (over the age of 60) CABG with only arterial grafts is a safe procedure and for this population complete arterial revascularisation has better clinic outcomes and it increases the quality of life.

REFERENCES

1. Dallan LA, de Oliveira SA, Lizboa LA et all: Complete myocardial revascularization using arterial grafts. 2000; 4: 179-183

2. Favoloro R: Saphenous vein graft in the surgical treatment of coronary artery disease: Operative technique. J Thorac Cardiovasc Surg 1969; 58: 178-85.

3. Kolesov VI: Mammary artery-coronary artery anastomosis as a method of treatment for angina pectoris. J Thorac Cardiovasc Surg 1967; 54: 535.

4. Lytle BW, Loop FD, Cosgrove DM: Longterm (5–12 years) serial studies of internal mammary artery and saphenous vein coronary bypass grafts. J Thorac Cardiovasc Surg 1985; 89: 248-58.

5. Calafiore AM, di Giammarco G, Teodori G, et al: Radial artery and inferior epigastric artery

as composite graft with internal mammary artery: Improved midterm angiographic results. Ann Thorac Surg 1995; 60: 517-23.

6. Campeau L, Enjalbert M, Lesperance J, et al: Atherosclerosis and late closure of aortocoronary saphenous vein grafts: Sequential angiographic studies at 2 weeks, 1 year, 5 to 7 years and 10 to 12 years after surgery. Circulation 1983; 68:1-7.

7. Barner HB: The continuing evolution of arterial conduits. Ann Thorac Surg 1999; 68:1-8

8. Galbut DL, Traad EA, Dorman MJ, et al: Seventeen-year experience with bilateral internal mammary artery grafts. Ann Thorac Surg 1990; 49: 195-201.

9. Dewar LR, Jamieson WR, Janusz MT, et al. Unilateral versus bilateral internal mammary revascularization. Survival and event-free performance.Circulation. 1995;92:8-13.

10. Naik MJ, Abu-Omar Y, Alvi A, ey al.Total arterial revascularisation as a primary strategy for coronary artery bypass grafting. Postgrad Med J. 2003;79:43-8.

11. Carpentier A, Guermonprez JL, Deloche A, et al: The aorta-to-coronary radial artery bypass graft. Ann Thorac Surg 1973; 16: 111-21.

12. Acar C, Jebara VA, Portoghese M, et al: Revival of the radial artery for coronary artery bypass grafting. Ann Thorac Surg 1992; 54: 652-9.

13. Calafiore A.M., Teodori G, Di Giammarco G.et al Coronary revascularization with the radial artery:new interes for an old conduit J Card Surg 1995;10:140-6

14. Hersh S. Barner M, Bailey MS Radial artery patency: are aortocoronary conduits superior to composite grafting?. Ann Thorac Surg 2003;77:794-9

15. Possati G, Gaudino M, Prati F, Long-term results of the radial artery used for myocardial revascularization.Circulation. 2003;108:1350-4 **16.** Lemma M, Mangini A, Gelpi G et al. Is it better to use the radial artery as a composite graft? Clinical and angiographic results of aorto-coronary versus Y-graft Eur J Cardiothorac Surg 2004; 26 :110–117.

17. Tatoulis J, Buxton BF,Completeer JA et al. Bilateral radial artery grafts in coronary recon-

Koşuyolu Heart Journal

Complete Arterial Revascularisation in Elder Patients. 23

struction:technique and early resalts in 261 patients.Ann Thorac Surg 1998;66:714-9

18. Loop FD, Lytle BW, Cosgrove DM, et al: Free (aorta-coronary) internal mammary artery graft: Late results. J Thorac Cardiovasc Surg 1986; 92: 827-31.

19. Calafiore A.M.; Di Giammarco G.; Luciani N et al.Composite arterial conduits for a wider arterial myocardial revascularization Ann Thorac Surg 1994;58:185-90

20. Cosgrove DM, Lytle BW, Loop FD et all. Does bilateral internal mammary artery grafting increse surgical risk? J Thorac Cardiovasc Surg 1988; 95: 850-6.